

Case: MK – Arterial Insufficiency

Case Report: 88 yo WF h/o poor circulation, MI; 9-mo hx of leg lesion; BKA planned.

**Week 0**



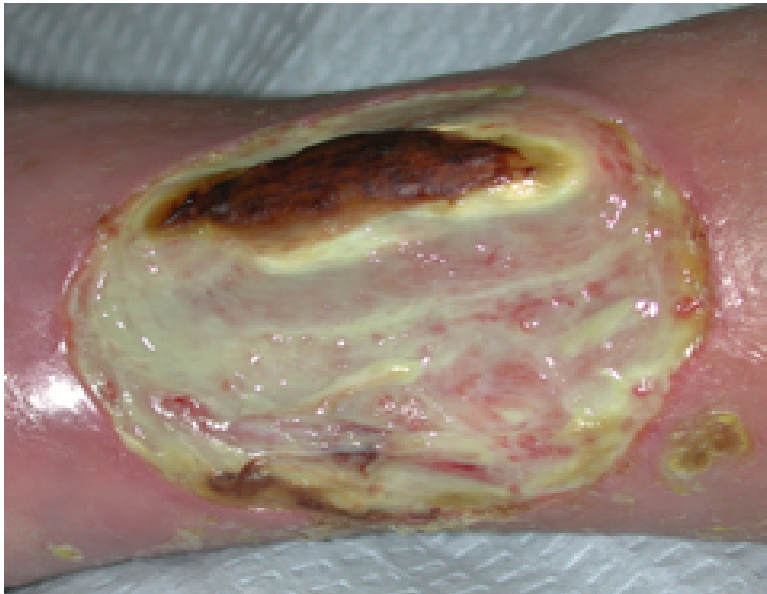

**Week 26**

