

Case: PC – Eczema

Case Report: 62 yo WF; Professional pastry chef w/ severe eczema on feet; Prior treatment included assorted creams; wound healed post TSOT.

Week 0



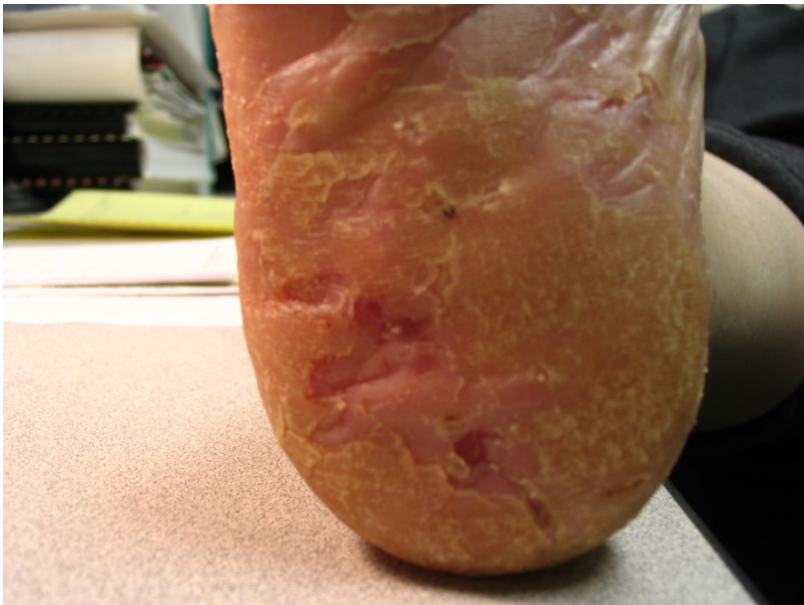

Week 4

