

Foot Ulcer

89 year old male. History of congestive heart failure; recalcitrant foot wound for 2 years with development of osteomyelitis; amputation scheduled.

Week 0



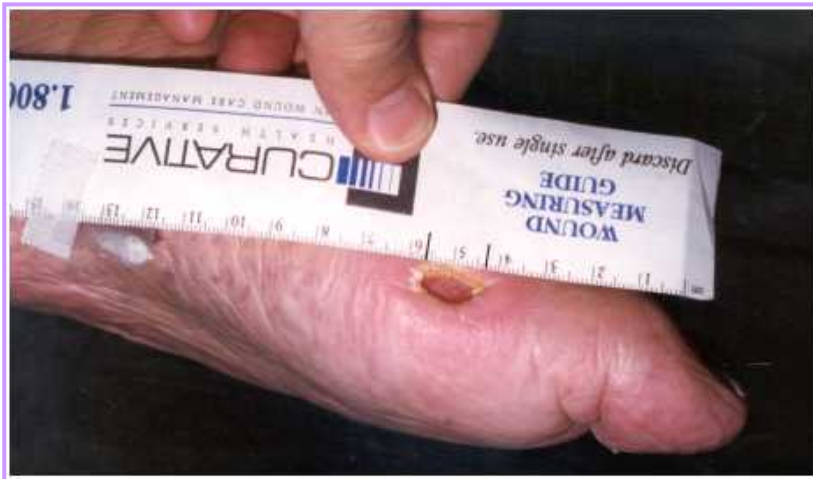

Week 15 EpiFLO Therapy



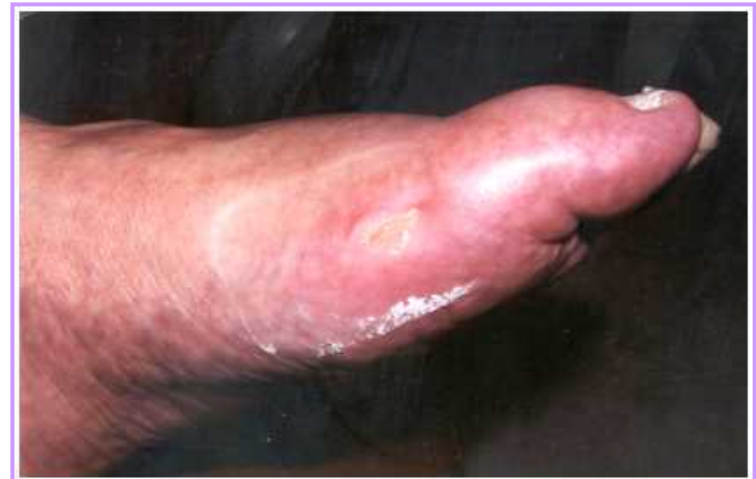

Amputation canceled due to complete wound healing