

Diabetic Foot Ulcer

77 year old male. History of diabetes (Type 1); 2 toes previously amputated; Development of osteomyelitis; below-the-knee amputation suggested.

Week 0



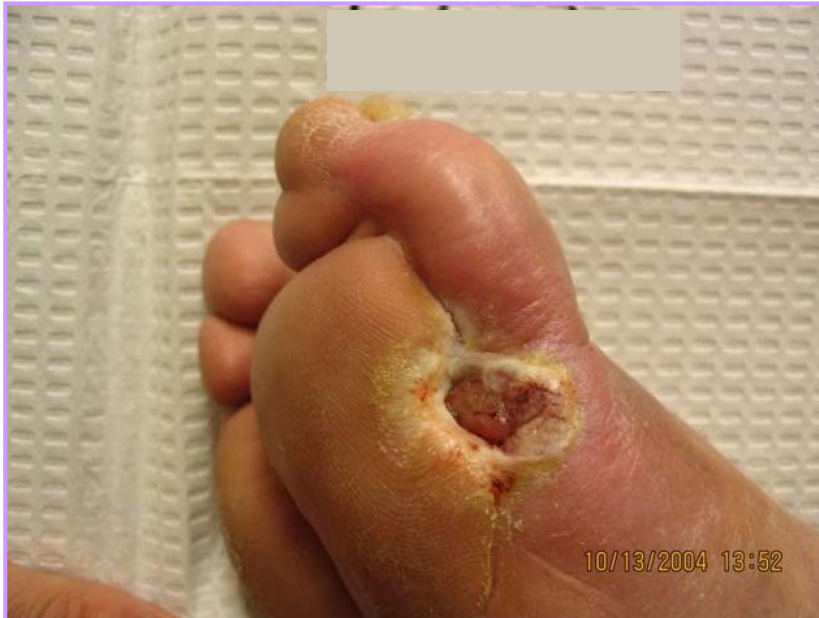

Week 15 EpiFLO Therapy



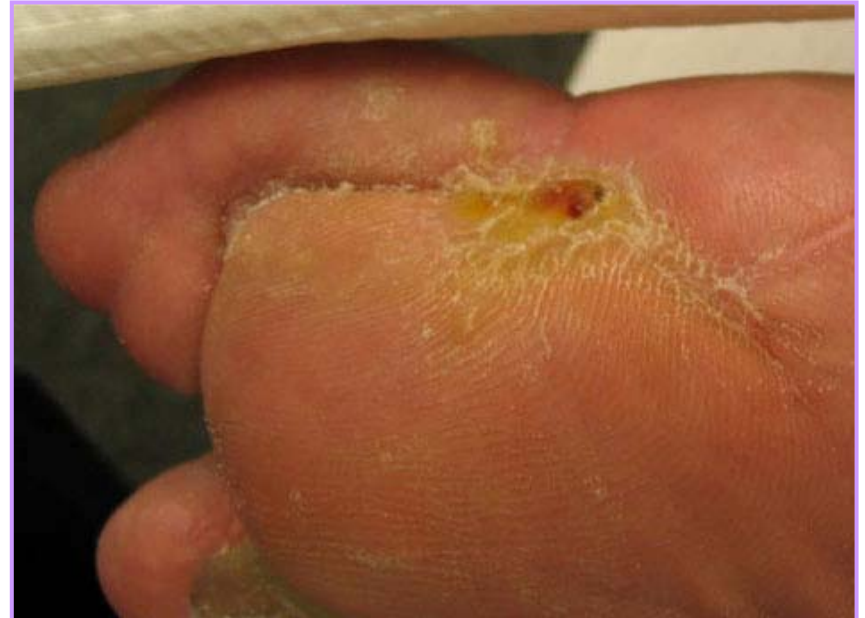

Amputation canceled due to stable wound healing