

Diabetic Foot Ulcer

32 year old male. **6 month history** diabetic foot ulcer; wound had been unresponsive to standard therapies; wound was closed after 2 weeks of EpiFLO therapy.

Week 0



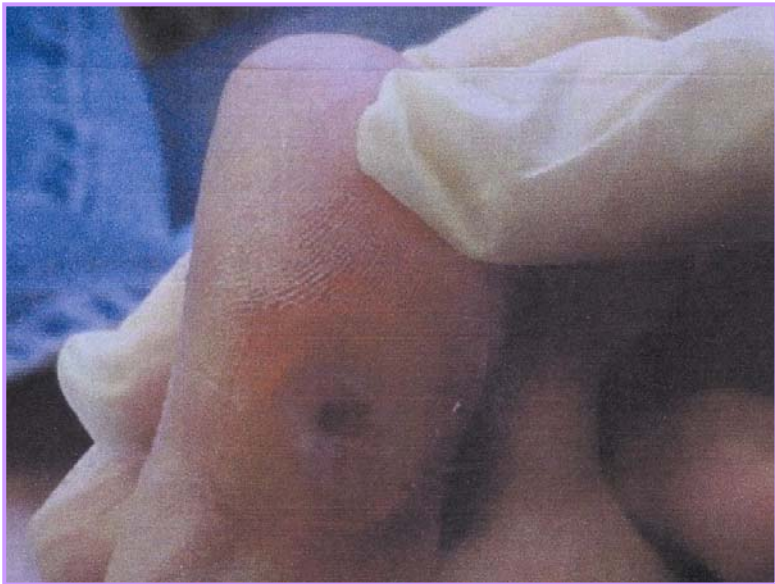

Week 2 EpiFLO Therapy



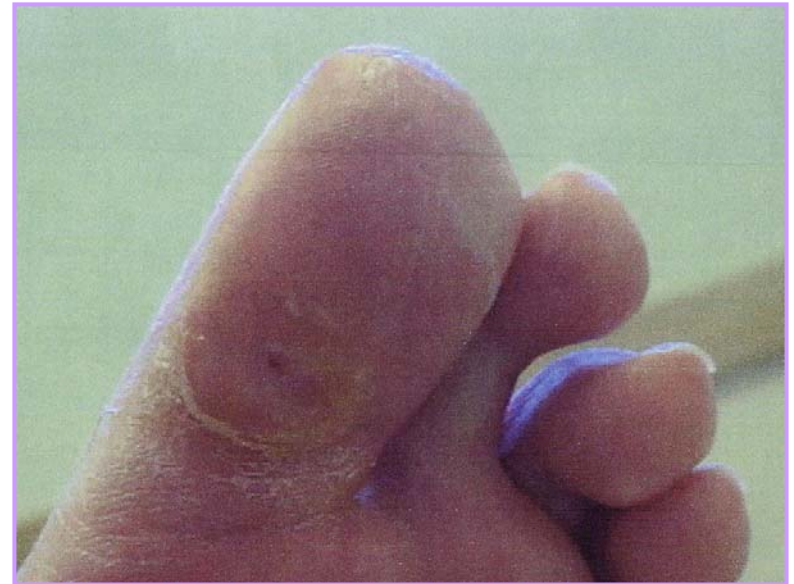

After 2 weeks of treatment, the wound was completely closed