

Diabetic Ischemic Foot Ulcer

62 year old female. **18-year history** diabetic/ ischemic ulcer on her right foot; below-the-knee amputation suggested; unresponsive to standard modalities.

Week 0



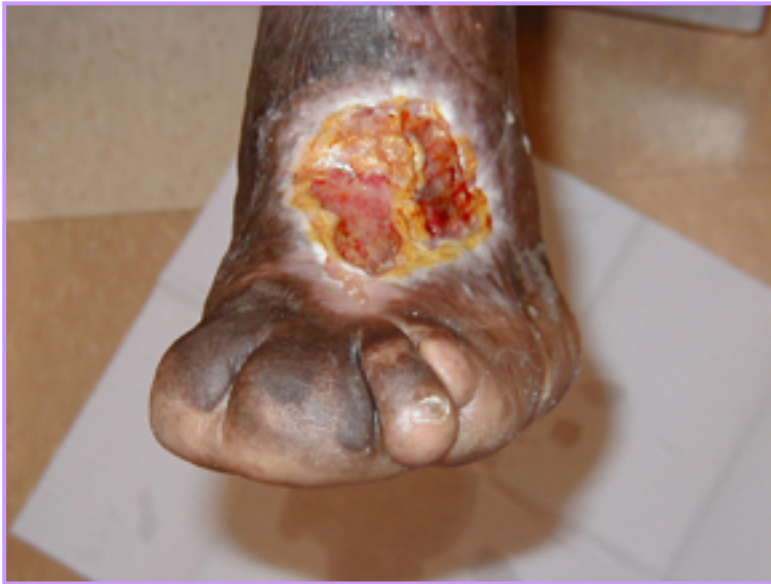

Ulcer is painless due to underlying diabetic neuropathy

Week 10 EpiFLO Therapy



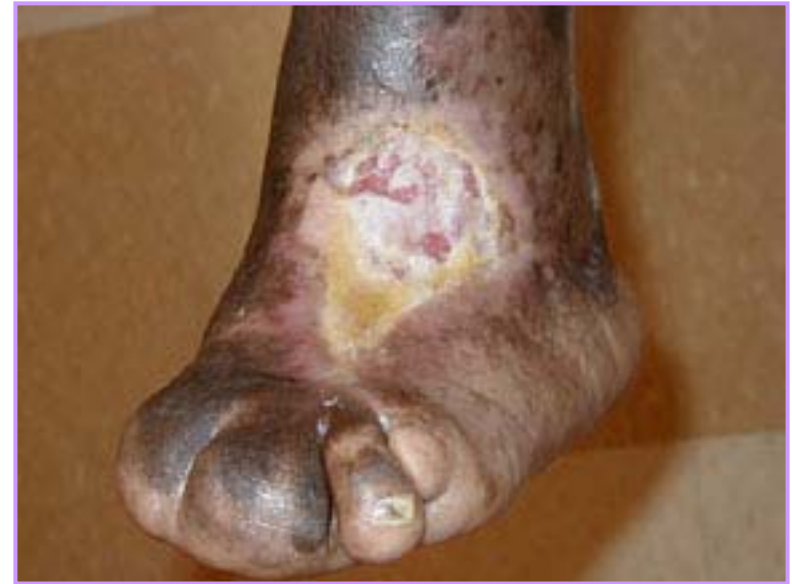

Patient reported that she had “feeling in her toes for the first time in many years”