

## Stump Ulcer

59 year old female. History of below-the-knee stump ulcer; unresponsive to standard multi-modal therapy; wound tender.

**Week 0**



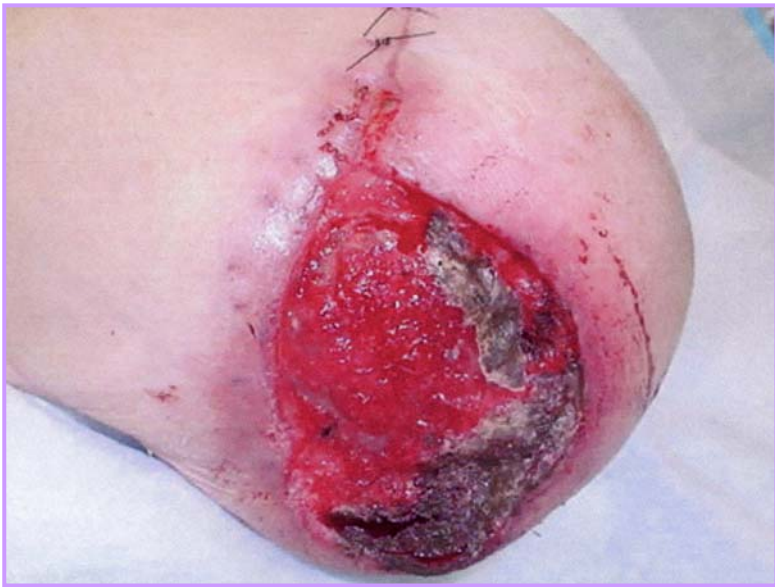

**Week 3 EpiFLO Therapy**



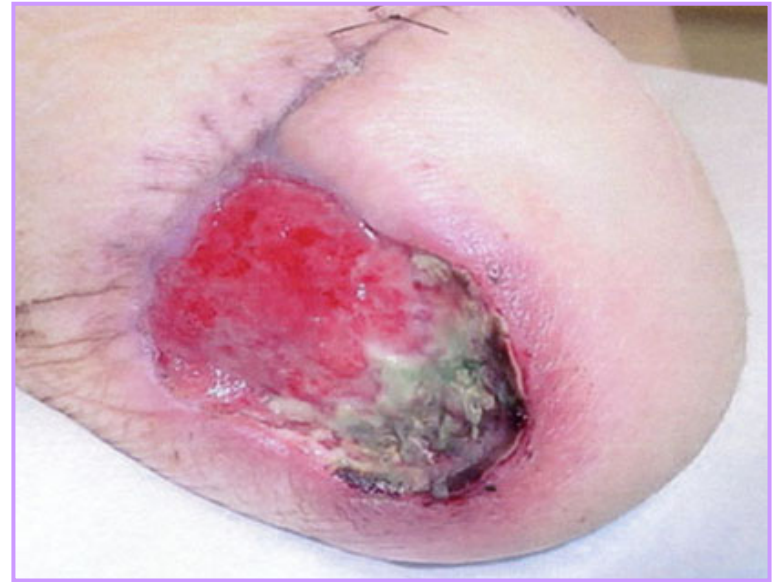

Lesion decreased in size to 44 x 24 x 8 mm and the patient was eligible for a split thickness skin graft