

Leg ulcerations / Pyoderma Gangrenosum

Female 54 yo; History of ulcerative colitis (colectomy 1.5 years previous); 3 x 3.9 cm x 1 – 4 mm with highly amorphous violaceous margins associated with mild trauma to region (pathergy). Pain 5/5 ['electrical jolt-like']; Prednisone.



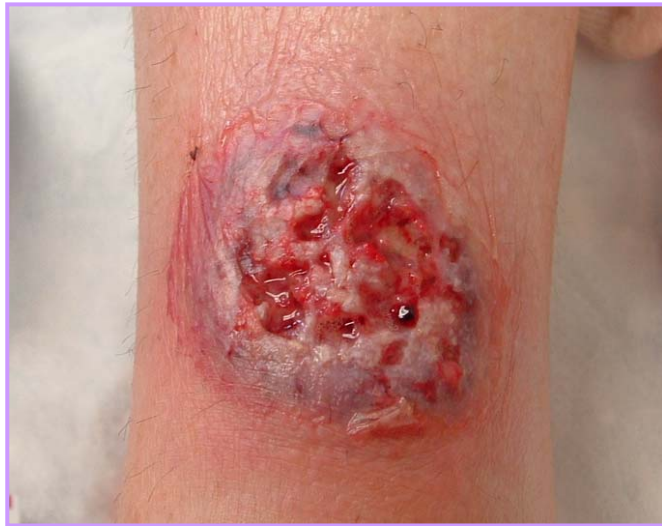

Pre-EpiFLO treatment; Pain 5/5



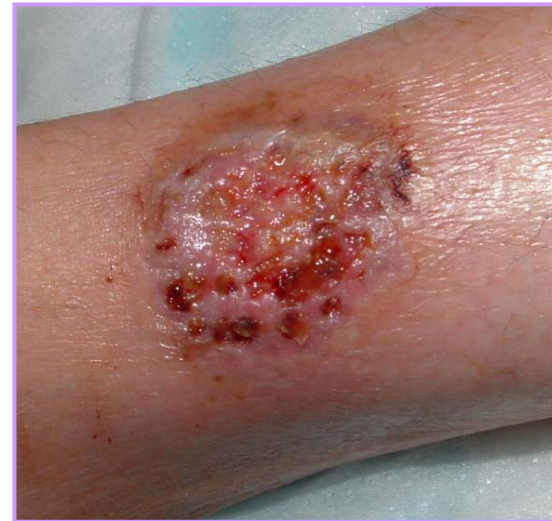

1 Week EpiFLO treatment; Pain resolved

Significant reduction in depth with remodeling in progress

converg Medical