

Leg Ulceration

20 year old female. Diabetes (Type 1) with 3-month history of ulceration in shin plaques; diagnosed necrobiosis lipoidica diabetorum (NLD; disease of small blood vessels).

Week 0



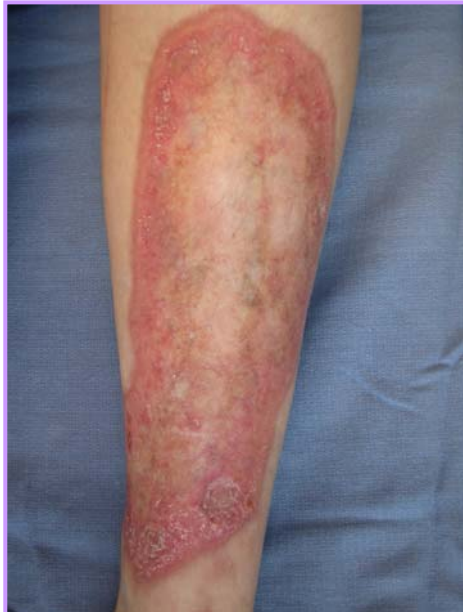

Week 1 EpiFLO Therapy



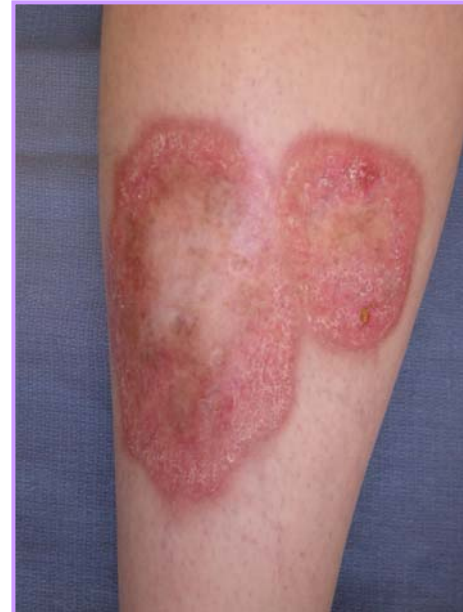

50% reduction in ulcer area