

Delayed Healing Leg Ulceration / Cellulitis

45 year-old male. Outpatient wound care clinic 1 month; Ulceration (regressive) lower anterior – tibial area (left leg) – edema (unable to see ankle), redness, heat, purulent drainage post cross-hatching wound bed, cellulitis.

Prior Treatments: Hydrogel, debridement with cross-hatching, Combiderm non-adhesive, Aquacel Ag; antibiotics IV and p.o. Clindamycin / Cipro

Week 0: Leg ulceration / cellulitis



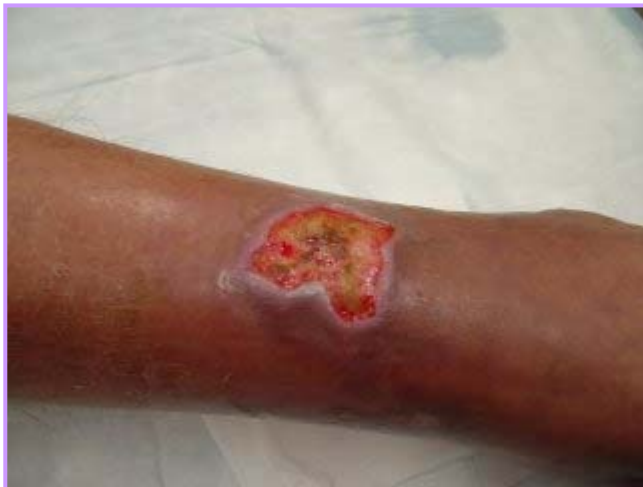

Week 6: Wound healing with complete epithelialization

