

Leg Ulcer

78 year old female. Two-month history of non-healing ulcer of left lower leg in patient with rheumatoid arthritis.

Week 0



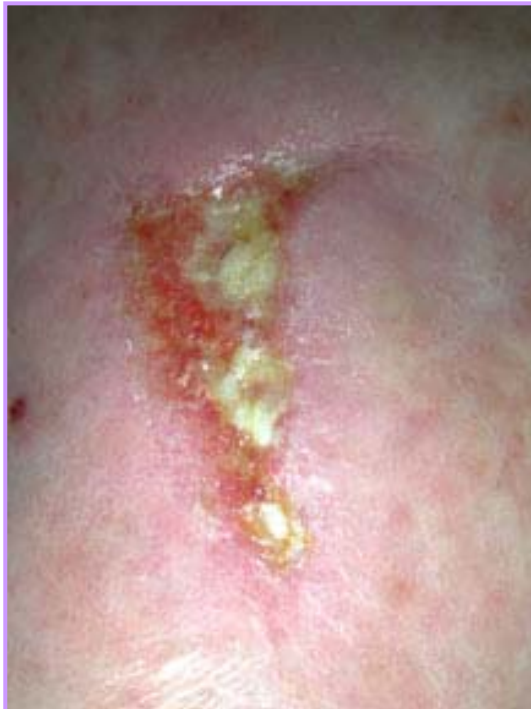

Wound measured 40 x 10 mm and was very tender

Week 5



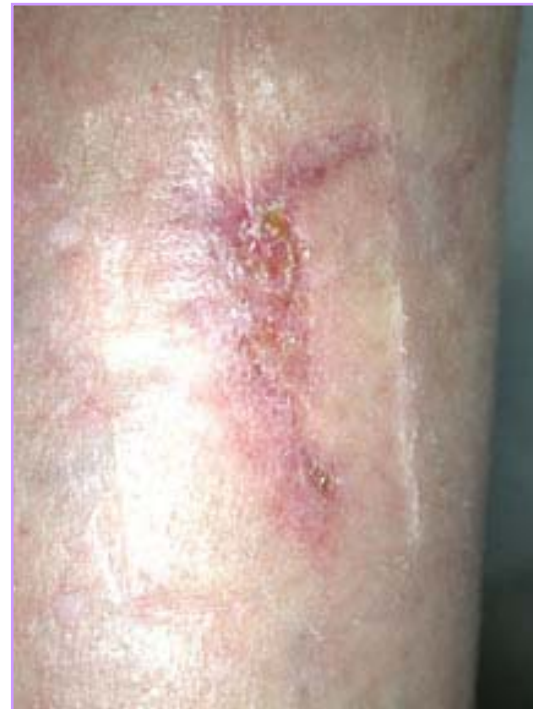

Pain markedly reduced and wound closed