

Venous & Arterial Leg Ulcers

86 year old female. History of lower leg venous & arterial ulcers; prior multi-modal therapies unsuccessful; Below-the-knee amputation planned.

Week 0



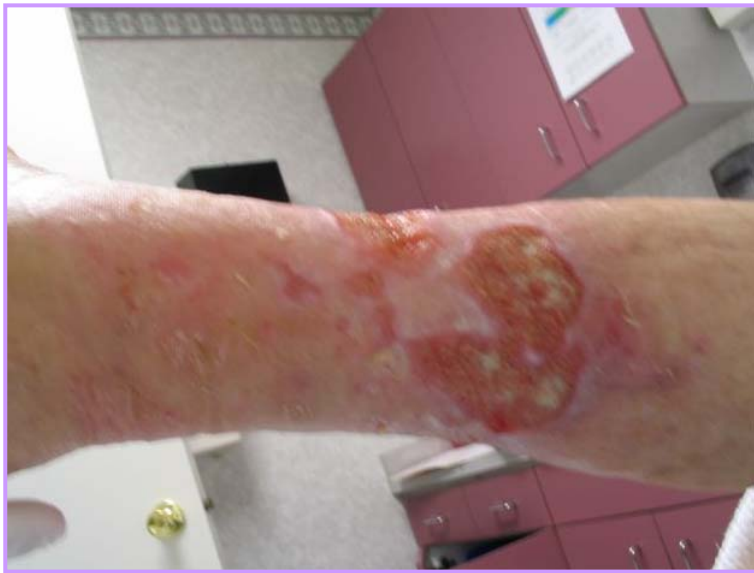

Week 10



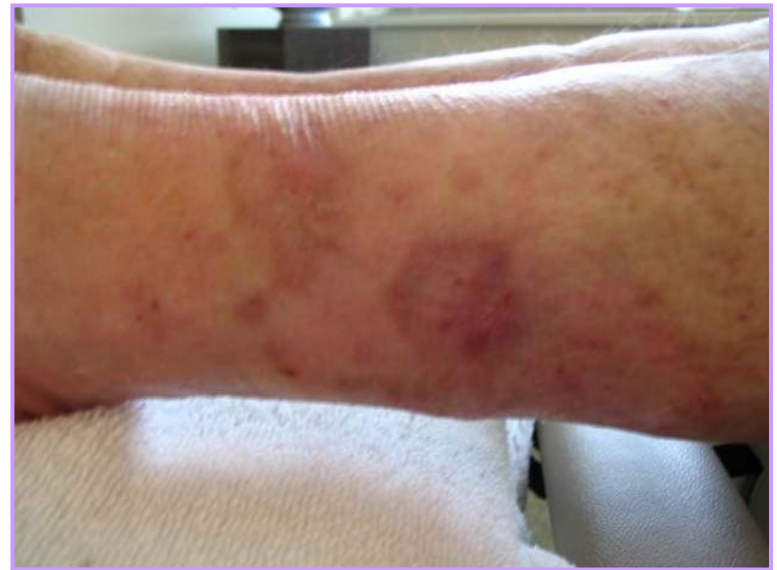

**Marked reduction in pain.
Wound remained closed
(follow-up exam at 6 months)**