

## Traumatic Foot Injury / Associated Deep Tissue Infection

55 year old male. Smoker; no comorbidities; originated from left foot being broken by a logging accident. On NPWT as inpatient 9 days then outpatient for 2 weeks to reduce size of wound. **Patient on anticoagulant with NPWT suction line showing presence of fresh blood - Switched to EpiFLO.** Continuous antibiotics (Cipro/Clindamycin to control deep tissue infection)..



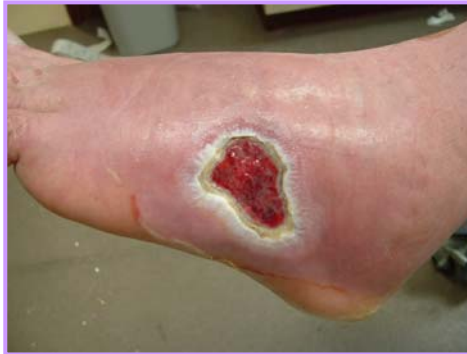

**Post-NPWT [3 weeks]** slow reduction of surface area by NPWT

3.3 x 2.6 cm; **EpiFLO applied**



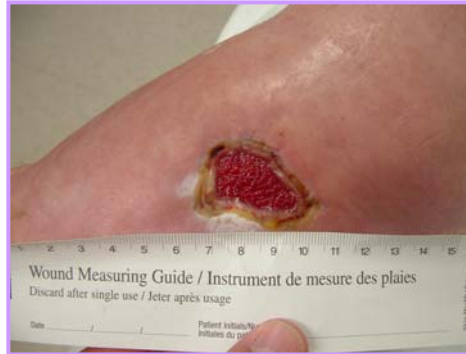

**1 week** of EpiFLO treatment (post-NPWT);  
2.7 x 1.7 cm



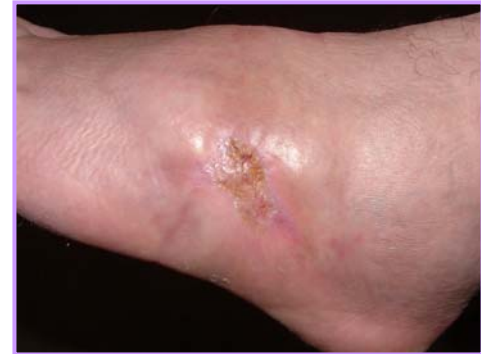

**4 Weeks** of EpiFLO treatment;  
complete re-epithelialization /  
0 mm depth