

Heel Pressure Ulcer

87 year old male. Hip fracture with sustained bed rest led to heel pressure ulcer (4.5 cm x 3 cm x 3 - 8 mm depth; Inpatient 9 weeks solely for wound; SWC utilized with recalcitrant wound healing; Patient discharged to community at Week 5.



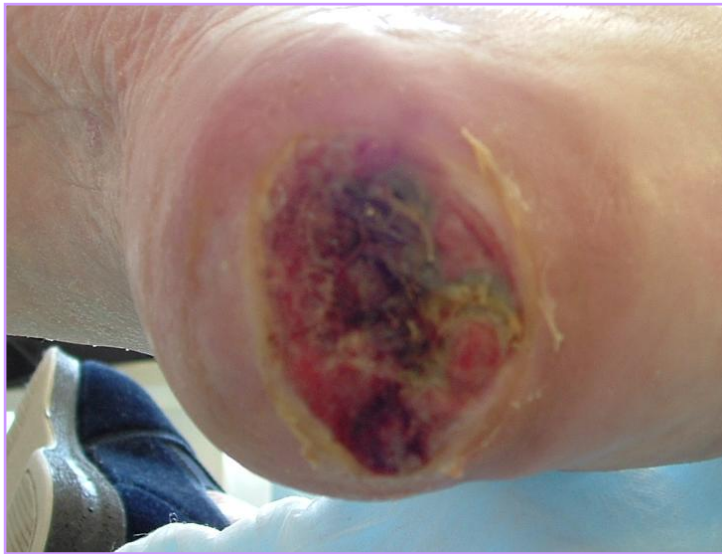

**Week 0: Pre-EpiFLO;
significant depth 3 – 8 mm**



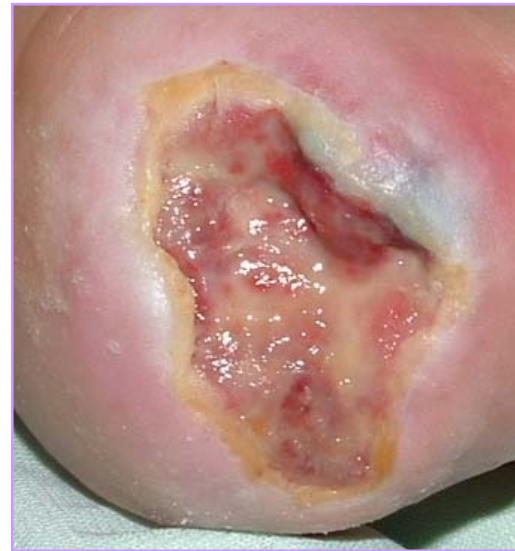

**Week 4: Wound healing with
significant reduction in depth (0-2
mm); Discharged following week
with healed / remodeled wound**