

Diabetic Toe Ulcerations

60 year old female. History of diabetes (Type II). Previous history of delayed complicated healing (surgical wounds). EpiFLO applied upon presentation due to history. Early healing (2 weeks) of distal wound along with significant progress to healing on proximal wound. Final healing (7 weeks) of proximal wound with significant improvement in health of tissues on toe. Patient very pleased with EpiFLO therapy and ability to carry on normal daily activities / work (had previous experience with NPWT).



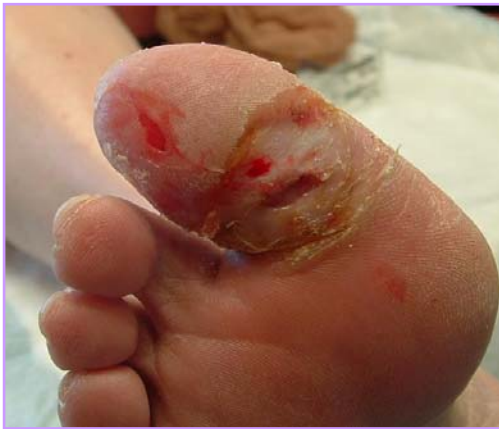

Week 0: Pre-EpiFLO



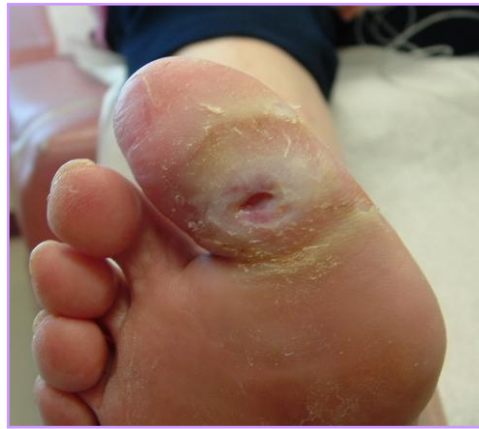

**Week 2: EpiFLO therapy;
Distal wound healed;
significant healing progress on
proximal wound**



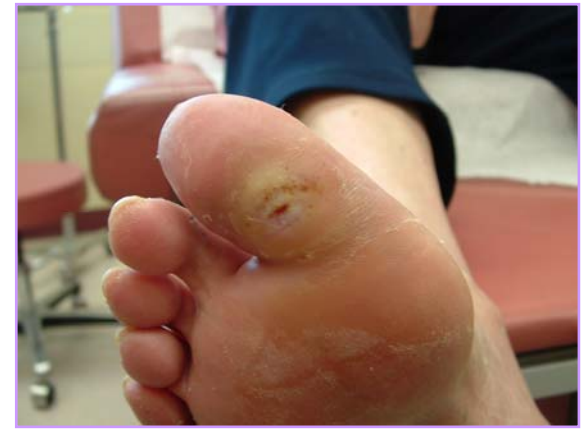

**Week 7: Wound healed
with re-epithelialization**